#### Bioscience Discovery, 12(1):05-11, Jan. - 2021

Open Access, Peer Reviewed, Referred Research Journal © RUT Printer and Publisher Print & Online available on https://jbsd.in ISSN: 2229-3469 (Print); ISSN: 2231-024X (Online) Research Article



# Histopathological changes induced by dimethoate in the liver of freshwater fish *Puntius ticto* (Ham)

Ganeshwade R. M. and V. D. Jadhav<sup>1</sup>

Department of Zoology, Smt. Meenalben Mehta College Panchgani Ta. Mahabaleshwar Dist. Satara 1Department of Zoology, Annasaheb Waghire College, Otur Tal. Junnar Dist pune 412409 E-mail: rmganeshwade@gmail.com Email: rmganeshwade@gmail.com

#### Article Info

ticto

#### Abstract

Received: 22-09-2020, Revised: 26-11-2020, Accepted: 11-12-2020 **Keywords:** Histopathology, liver, acute & chronic toxicity, dimethoate, *Puntius* 

The present investigation deals with the histopathological changes induced by dimethoate on the liver of Puntius ticto (Ham). Puntius ticto a freshwater fish exposed to lethal (5.012ppm) and two sub-lethal (2.506 & 1.253 ppm) concentration of dimethoate for acute (four days) and chronic (sixty days) exposure. After lethal exposure liver showed significant changes. Marked swelling and compact arrangement of hepatocytes were observed. Vacuoles were seen in the cytoplasm and nuclei continue to be pyknotic and eccentric. There were cloudy swellings of the cells with large vacuoles, degenerated sinusoids, disorganized hepatic cords and loss in shape of hepatocytes was observed. Long-term exposure also showed swelling of hepatocytes, vacuolation in the hepatocytes, disorganized hepatic cords and loss of shape of hepatocytes i.e., cell wall rupture. Lining of bile duct was also observed ruptured, cell necrosis and focal fibrosis was observed in both the sub-lethal exposures. Vacuoles were also seen in the cytoplasm of hepatocytes and nuclei continued to be pyknotic and eccentric. The granulotoma condition was observed in all concentrations during short and long-term exposure. The above changes showed that the severity of damage is dependent upon the dose of concentration.

#### INTRODUCTION

India is primarily an agro-based country where more than 60-70% of its population depends on agriculture. However, 30% of its agricultural produce is lost owing to pest infestation. Due to the absence of better alternative deployment of pesticides become inevitable despite their known hazardous effects. In India utilization of pesticides is about 3% of total world consumption and is increasing at the rate of 2-5% per annum (Bhadbhade *et al.*, 2002). Extensively used pesticides in agriculture, forestry, public health and veterinary practices are run off from fields into the ponds, lakes and rivers and causing serious concern about water pollution. Pesticides and related chemicals destroy and eradicate the economically important species either indirectly through breaking the biological chains or directly produces toxic stress and chemical changes. Predominantly, as a result of extensive application of pesticide, large scale mortalities of fish occurred widely (Srivastava and Srivastava, 1994). Ten million of fish are killed every year by a wide variety of different pollutants from many sources like municipal, agricultural and industrial. From industrial and agricultural operations, these compounds find their way in to the natural water resources and affect the aquatic organism (Tilak *et al.*, 2007).

The freshwater fishes constitute one of the major sources of nutritious food for humans. Fish

are largely being used for assessment of the quality of aquatic environment and as such can serve as bioindicators of environment pollution. Among the aquatic species, the fish are the major targets of toxicants like pesticides. Hence pollutants such as pesticides may significantly damage certain physiological and biochemical processes when they enter into the organs of fishes (John, 2007; Banaee et al., 2011). Due to accumulation of these pesticides in tissues produces many physiological, histological and biochemical changes in the fishes and freshwater fauna by influencing the activities of several enzymes and metabolites (Nagarathnamma & Ramamurthi, 1982). Fish health may thus reflect, and give a good indication of the health status of a specific aquatic ecosystem. Histological analysis appears to be a very sensitive parameter and is crucial in determining cellular changes that may occur in target organs, such as the gills, liver and kidney (Dutta, 1996). Therefore, histological investigation may be cost effective diagnostic tool for infectious and non-infectious fish diseases and can therefore be used to assess the health of fish populations by analyzing selected target organs (Van Dyk and Pieterse, 2008). Dimethoate is an organophosphorus insecticide widely used against vegetable and fruit sucking aphids, mites and saw flies. Exposure to chemical pollutants may cause many molecular, biochemical changes in the fish which precede cellular and systemic dysfunctions. So that, if appropriate parameters are monitored, early warning signs of distress may be detected (Palmes, 1976). However there has been little information regarding the adverse effect of dimethoate on the liver of fishes. Keeping this in mind present study was undertaken to assess the toxicological manifestation of a dimethoate on the liver of freshwater fish, Puntius ticto.

# MATERIAL AND METHODS

The freshwater fish *Puntius ticto* were collected from the freshwater sources around Aurangabad city. They were acclimatized in aged, dechlorinated and well aerated water for two weeks in the laboratory. During acclimatization they were fed on alternate days with pieces of live earthworms. The LC<sub>50</sub> values are determined by following the guidelines given by committee of toxicity tests with aquatic organism (Annon, 1975) and Probit Analysis Method (Finney, 1971). The 20 healthy and acclimated fishes showing normal activity were exposed to lethal concentration (5.012ppm) for 96h (Acute Study) and sublethal

concentrations (2.506ppm and 1.253ppm) for 60 days (Chronic Study). Simultaneously a control group of healthy fishes were maintained under identical conditions. After commencement of exposure period fishes were killed by decapitation and liver is removed and fixed in Bouins fluid for 24h and processed according to standard procedure of routine microtechnique. For staining double stain method was followed by using Hematoxylin and Eosin and mounting was done in DPX.

#### **RESULTS AND DISCUSSION** Histology of Liver:

The single lobe of a normal liver section shows that it is formed of tiny irregular lobules separated by thin connective tissue partitions. The lobules are filled with polygonal cells called as parenchymal cells or hepatocytes. Polygonal cells having distinct central nuclei with nucleoli. The hepatocytes are arranged in cords, filled with clear cytoplasm. The blood spaces are lined by connective tissue (Fig A)

# Histopathology of Liver:

Fish exposed to lethal concentration of dimethoate showed marked changes in the histological architecture of liver. Marked swelling and compact arrangement of hepatocytes were observed. Vacuoles were seen in the cytoplasm and nuclei continue to be pyknotic and eccentric. There were cloudy swellings of the cells with large vacuoles, degenerated sinusoids, disorganized hepatic cords and loss in shape of hepatocytes was observed. The inter-cellular space became wider due to connective tissue damage. Shrinkage and dilation of blood vessels was also observed. Haemorrhage, widening of blood sinusoids and rupture in the lining of bile duct was observed (Fig. B).

Long-term exposure also showed swelling of hepatocytes, vacuolation in the hepatocytes, disorganized hepatic cords and loss of shape of hepatocytes i.e., cell wall rupture at both the sublethal concentrations. Lining of bile duct was also observed ruptured, cell necrosis and focal fibrosis was observed in both the sub-lethal exposures. Vacuoles were also seen in the cytoplasm of hepatocytes and nuclei continued to be pyknotic and eccentric. These changes were prominent in higher concentration than at lower concentration. The granulotoma condition was observed in all concentrations during short and long-term exposure. The above changes showed that the severity of damage is dependent upon the dose of concentration

# Bioscience Discovery, 12(1):05-11, Jan. - 2021

and exposure time (Fig C, D, E and F). Liver plays a key role in maintaining the internal homeostasis in vertebrates. Having a rather dynamic structure, it is a good study model since it regulates many, metabolic and physiological processes (Signer 1998). Liver also is the main organ of detoxification (Dutta et al., 1993), it regulates metabolism, transforms, excrete xenobiotics and helps in detoxification, that suffers serious morphological alterations in fish exposed to pesticides (Rodrigues and Fanta 1998). Alterations in the liver may be useful as a marker that gives prior indication of physiological alterations on exposure to environmental stressors such as pesticides. Tissue injuries and damage caused by pesticide resulted to reduced survival, growth, fitness and the low reproductive success or increase pathological susceptibility to agents of (Lakshmaiah, 2016)

Bhattacharya and Mukherjee (1975) studied effect of endrin on hepatopancreas of Clarias batarachus and observed degenerative changes as liver cord disarray, vacuolation, necrosis, rupture, vacuolation of the hepatic cells with binucleated and enlarged nucleus. They also reported that histopathological effects of endrin were proportionally greater in fishes exposed to higher concentration of endrin. Robert and Summerfelt (1975) studied cadmium induced histopathological changes in gold fish and observed granulotoma formation in the liver. Sastry and Sharma (1979) studied endrin induced changes in liver histology of Channa punctatus and observed swollen hepatic cells, liver cord disarray, necrosis vacuolation in cytoplasm, increase in size of nucleus, ruptured cell membrane and widened inter-cellular spaces due to connective tissue damage. Similar results were observed in the Puntius ticto during present investigation.

Mandal and Kulshrestha (1980) studied histopathological changes induced by sumithion in *Clarias batarachus* and observed severe necrosis on 90<sup>th</sup> day than the 45<sup>th</sup> day. Loss of polygonal shape of hepatic cells, vacuolation in cells, rupture and disintegration of cellular wall which leads to formation of multinucleate giant cells. Hanumante *et al.*, (1981) reported disarray of hepatic cords, clumped hepatocytes and prominent increase in blood sinusoids in *Channa gachua* treated with mercuric chloride. Kumar and Pant (1981) showed vacuolation within and outside the hepatocytes and severe necrotic changes in the liver of *Puntius conchonius* on copper and zinc treatment. Kamble

(1983) studied histopathological changes in the liver of L. thermalis exposed to sumithion and BHC. Exposure to BHC showed vacuolated hepatic cells, pyknotic nuclei, coagulation of hepatocytes and shrinkage of parenchymal cells; while sumithion toxicity resulted in vacuolation in hepatic cells, swelling of parenchymal cells with pyknotic nuclei, liver cord distortion and necrosis in parenchyma with degenerative lesions. Khalid et al., (1986) studied histopathological changes in the liver of B. ticto and R. daniconius exposed to suquin and recorded hyperplasia, rupture of hepatocytes, pyknotic nuclei, denucleated hepatocytes and aggregation of nuclei and vacuolation. Ramlingam (1988) studied effect of DDT, malathion and mercury on liver morphology of Sarotherodon mossambicus and reported changes like necrosis, fatty degeneration and red cell occlusion in portal vessel, engorged blood vessels congestion, vacuolar degeneration of hepatocytes, necrosis of pancreatic cells and fatty changes in peripancreatic hepatocytes.

Radhaiah and Rao (1992) have exposed T. mossambica sub-lethal concentration to of fenvalerate for 10 and 20 days and noted histopathological lesions such as vacuolated hepatocytes, cell necrosis, movement of nuclei to the cell periphery, pyknotic nuclei and cytoplasmic degenerations in the liver tissue. Dutta et al., (1993) observed compactly arranged hepatic cells with prominent nuclei and nucleolus, shrinkage of hepatic cells, degeneration of cell membrane; vacuolation in the cytoplasm, nuclei became pyknotic and eccentric after 48 hrs. exposures to malathion in Heteropneustes fossilis. After 96 hrs. exposure they observed vacuolization, pyknotic and eccentric nuclei, displacement of nuclei, rupture of membrane, binucleate or multinucleate cells at several areas and some cells became necrotic and complete extrusion of nuclei. Moza et al., (1993) studied effect of cadmium on liver of Carassius auratus and observed necrotic cells, fibrosis, granulotoma, dilated sinusoids with full RBC on 15<sup>th</sup> day and on 40<sup>th</sup> day they observed pathological lesions in liver parenchyma, cell wall lysis, swollen hepatocytes, granulated cytoplasm, vacuolation within cytoplasm and hepatocytes lost polygonal shape. Dwivedi and Sarin (1996) studied histopathological changes in the liver of the cat fish Heteropneustes fossilis induced by triaromatic hydrocarbon. They observed severe necrosis, pyknosis and disintegration of hepatocytes cells on the 30<sup>th</sup> day. The complete disintegration of

# Ganeshwade R. M.

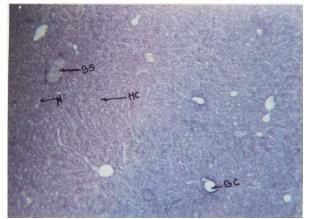

Fig A) T.S. of liver of *Puntus ticto* (Control), Haematoxylin/Eosin 100X **BC**-Bile canaliculi, **BS**-Blood sinusoids **HC**-Hepatocytes N-Nucleus

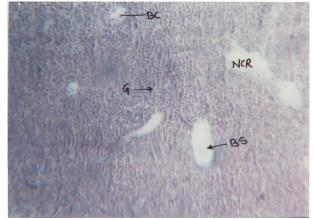

Fig.C) T.S. of liver of *Puntius ticto* after 2.506 ppm exposure dimethoate Haematoxylin/Eosin 200X BC-Bile canaliculi, BS-Blood sinusoids G-Granulotoma, NCR-Necrosis

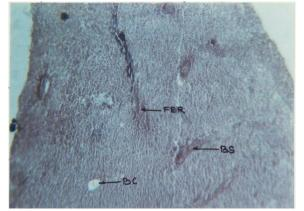

Fig.E) T.S. of liver of *Puntius ticto* after 1.253 ppm exposure to dimethoate, Haematoxylin/Eosin 100X BC-Bile canalicule BS-Blood sinusoids

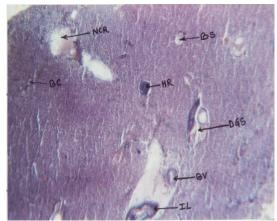

Fig B) T.S. of liver of *Puntius ticto* after 5.012 ppm exposure to dimethoate,Haematoxylin/Eosin 100X BC-Bile canaliculi, BS-Blood sinusoids BV-Blood vessel DGS-Degenerated blood sinusoids HR-Hemorrhage, IL-Islets of Langerhans NCR-Necrosis

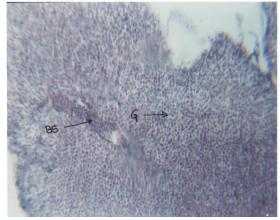

Fig. D) T.S. of liver of *Puntius ticto* after 2.506 to dimethoate, Haematoxylin/Eosin 100X BS-Blood sinusoids G-Granulotoma

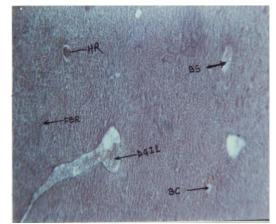

Fig.F) T.S. of liver of *Puntius ticto* after 1.253 ppm exposure to dimethoate, Haematoxylin/Eosin 100X BC-Bile canaliculi BS-Blood sinusoids

# Bioscience Discovery, 12(1):05-11, Jan. - 2021

hepatocyte leading to tumor formation is indicative of carcinogenic degeneration, oedema formation, hypertrophy and atrophy were observed. Banerjee and Bhattacharya (1997) reported the vacuolation of the hepatocytes, pyknosis in many necrotic cells, necrosis of the exocrine pancreatic tissue and disintegration of sinusoids in the hepatopancreas of Channa punctatus exposed to elsan, mercury and ammonia for 90 days. Das and Mukherjee (2000) observed marked swelling of hepatocytes, diffuse necrosis, disrupted architecture of liver tissue, distended sinusoids, damaged central veins and degeneration of endothelial lining cells in Labeo rohita treated with hexachlorocyclohexane. Cengiz et al., (2001) studied effects of thiodon on the liver of Gambusia affinis and observed degeneration, hypertrophy, sinusoid enlargement, hemorrhage, pycnosis, displacement of nuclei, vacuolization of cytoplasm, infiltration of mononuclear cell lymphocyte and congestion in liver. Similar results were observed during present investigation. Sakr et al., (2001) studied the effect of organophosphorus insecticide (Hostathion) on the liver of the catfish Clarias gariepinus and found liver cord disarray, cytoplasmic vacuolization of the hepatocytes, damage of blood sinusoid, blood vessel congestion and inflammatory leucocytic infiltrations. Sakr and Jamal (2005) observed cytoplasmic vacuolization of hepatic cells, inflammatory leucocytic infiltrations, congestion of blood vessel, necrosis and fatty infiltrations in the liver of catfish Clarias gariepinus exposed to fenvalerate. Avoola and Ajani (2008) observed severe necrosis, hemorrhage and vacuolization in the liver of cypermethrin treated fish Nile tilapia Oreochromis niloticus. Velmurugan et al., (2009) observed cloudy swelling hepatocytes, congestion, degeneration, of karyolysis, karyohexis, dilation of sinusoids and nuclear hypertrophy in the liver of freshwater fish *Cirrhinus mrigala* exposed to dichlorvos. Lawrence and Ogbomida (2010) studied histopathological effects of gammalin 20 on the liver of African catfish Clarias gariepinus and observed mild necrosis, swelling of blood vessels, pyknosis and vacuolization. Radhakrishnan and Hemalatha (2010) observed large number of hepatocytes with pyknotic nuclei, dilated and congested hepatic blood vessels, inflammatory leucocytic infiltration, hepatocytes with marked cytoplasmic vacuolization, and distended sinusoids. marked swelling degeneration in the endothelial lining cells in the liver of Channa striatus exposed to cadmium chloride. Tripathi et al., (2011) studied lindane

intoxication in the freshwater fish Catla catla and reported swollen and ruptured parenchymal cells, loss of cord structure, vacuoles filled with cellular debris, focal necrosis and significant increase in Kupffer cells. Hasina and Mithra (2014) studied histopathological changes in the liver of Heteropneustes fossilis under chlorpyrifos 20EC intoxication and reported congestion of central vein, hepatocytes, degeneration of cvtoplasmic vacuolization, hepatocytes with pyknotic nuclei, hepatoportal thrombosis in blood vessel. hemorrhage around central vein and necrosis. Lakshmaiah (2016) studied effect of phorate on the liver of Cyprinus carpio and observed severe degree of atrophy of liver cords, degeneration of hepatocytes, cloudy swelling of hepatocytes, nuclear hypertrophy and nuclear degeneration along with focal necrosis. Srinivasarao et al., (2018) observed prominent degeneration and necrosis, degeneration of hepatocytes, prominent atrophy, vacuolated cytoplasm, ruptured blood vessels and disposition of hepatic cords in the liver Ctenopharyngodon idella under deltamethrin 11% EC exposure.

**CONCLUSION:** Significant Histopathological alterations were observed in the liver of *Puntius ticto* under dimethoate toxicity. swelling of hepatocytes, vacuolation in the hepatocytes, disorganized hepatic cords and loss of shape of hepatocytes, cell necrosis and focal fibrosis, Vacuolated hepatocyte with pyknotic and eccentric nuclei and granulotoma. These histopathological changes in the liver are not only dependent on the concentration of the pesticide but also on the length of the fish exposure period.

# Acknowledgement

I am thankful to the Head, Department of Zoology, Dr. Babasaheb Ambedkar Marathwada University who allowed me all necessary facilities to do my work. I am grateful to the Principal, Smt. Meenalben Mehta College Panchagani Ta. Mahabaleshwar, Dist. Satara for their kind help and inspiration

#### REFERENCES

Annon, 1975. Recommendations of the committee on methods for toxicity tests with fish, macro-invertebrates and amphibians. *EPA*, *Oregon* p. 61.

**Ayoola SO, and Ajani EK, 2008.** Histopathological Effects of cypermethrin on juvenile African catfish (*Clarias gariepinus*). *W. J. Biol. Res.*, **1**(2):1-14.

Banaee M, Mirvaghefei AR, Majazi AB, Rafei GR, Nematdost B, 2011. Hematological and Histopathological study of Experimental Diazinon Poisoning in common carp fish (Cyprinus carpio). *J of Fish.*, (Iranian J of Natural Resources). **64**(1): 1-14.

**Banerjee S, and Bhattachharya S, 1997.** Histopathological changes induced by chronic nonlethal levels of elsan, mercury and ammonia in the liver of *Channa punctatus* (Bloch). *J. Environ. Biol.*, **18** (2):141-148.

Bhadbhade BJ, Sarnaik SS, Kanekar PP, 2002. Bioremediation of an industrial effluent containing monocrotophos. *Curr. Microbiol.*, **45**:346-349.

Bhattacharya S, Mukherjee S and Bhattacharya S, 1975. Toxic effects of endrin on hepatopancreas of the teleost fish, *Clarias batrachus* (Linn.). *Indian J. Expt. Biol.*, 13: 185-186.

Cengiz, EI, and Unlu E and Balci K, 2001. The histopathological effects of thiodon on the liver and gut of mosquito fish, *Gambusia affinis*. J. Environ. Sci. *Health.*, B **36** (1): 75-85.

**Das BK and Mukherjee SC, 2000.** A histopathological study of carp (*Labeo rohita*) exposed to hexa chlorocyclo hexane. *Veterinarski Arhiv.*, **70**(4): 169-180.

**Dutta HM, 1996.** A composite approach for evaluation of the effects of pesticides on fish. In: Fish morphology, (Eds) *J.S.D. Munshi and H.M. Dutta. Science Publishers Inc.* 

**Dutta HM, Adhikari S, Singh NK, Roy PK and Munshi JSD, 1993.** Histopathological changes induced by malathion in the liver of a freshwater catfish, *Heteropneustes fossilis* (Bloch). *Bull. Environ. Contam. Toxicol.*, **51**: 895-900.

**Dwivedi HR and Sarin R, 1996.** Histopathological changes in the liver of the cat fish, *Heteropneustes fossilis* induced by Tri-Aromatic Hrdrocarbon. *J. Ecotoxicol. Environ. Monit.*, **6**(4):273-278.

**Finney DJ, 1971.** Probit analysis 3<sup>rd</sup> ed. *Cambridge University Press.* P. 50-80.

Hanumante MM, Kulkarni SS and Deshpande UD, 1981. Histopathological changes in neurohepatopancreas of fresh water fish *Channa gachua* following the chronic exposure to two molluscicide, Mercury chloride and sodium pentachlorophenol. *Biol. J. Vol.* III (1): 64-65.

Hanumante MM, Kulkarni SS and Deshpande UD, 1981. Histopathological changes in neurohepatopancreas of fresh water fish *Channa gachua* following the chronic exposure to two molluscicide, Mercury chloride and sodium pentachlorophenol. *Biol. J.* Vol. III (1): 64-65.

**Hasina BB, Mishra D, 2014.** Histopathological changes in liver tissue of *Heteropneustes fossilis* exposed Chlorpyrifos (20% EC). *Ind J App. Res.*, **4**(7):237-240.

John P, 2007. Alteration of certain blood parameters of freshwater teleost Mystus vittatus after chronic exposure to Metasystox and Sevin. *Fish Physiol. Biochem.*, 33: 15-20.

Kamble SB, 1983. Effect of pesticide on fresh water fish *Lepidocephalichthys thermalis* (C&V) from Marathwada

region. *Ph.D. thesis*, *Dr. Babasaheb Ambedkar Marathwada University*, *Aurangabad*.

Khalid S, Shakeela S and Wagh SB, 1986, Chronic toxicity of suquin (quinalphos 25% w/w) in two freshwater cyprinid fishes, *Barbus ticto* and *Rasbora daniconius* (Ham)-Effect on glycogen and protein in liver and muscles. *J. Curr. Biosci.*, **3**(4): 135-138.

Kumar S and Pant SC, 1981. Histopathological effects of acutely toxic levels of copper and zinc in gills, liver and kidney of *Puntius conchonius* (Ham). *Ind. J. Expt. Biol.*, 19: 191-194.

Lakshmaiah G, 2016. Effect of phorate lethal concentrations on the histological aspects of liver in common carp, *Cyprinus carpio* (Linnaeus,1758). *Int. J. Chem. Stud.*, **4** (4): 06-09.

Lawrence E and TE Ogbomida, 2010. Histopathological effects of Gammalin 20 on African Catfish (*Clarias gariepinus*). App. Environ. soil Sci., Hindawi Publishing Corporation, Article ID 138019 P-8.

Mandel PK and Kulshrestha AK, 1980. Histopathological changes induced by the sublethal concentrations of sumithion in *Clarias batrachus* (Linn). *Indian J. Expt. Biol.*, **18**(5): 547-552.

**Moza U, Glazerbook J and Mitchell BM, 1993.** Pathological response of gold fish, *Carassius auratus* (L) to cadmium at sublethal levels. *Third Ind. Fish. Forum. Proceedings, Pantnagar*, 11-14 oct. pp.181-189.

Nagratnamma and Ramamurthi R, 1982. Metabolic depression in the freshwater teleost *Cyprinus carpio* exposed to an organophosphate pesticide. *Curr. Sci.*, **51** (B): 668-669.

Palmes ED, 1976.Measurement and sub-clinical effects of chemicals. *Clin. Toxicol.*, 9: 723.

**Radhaiah V and Rao KJ, 1992.** Fenvalerate toxicity to the liver in a freshwater teleost *Tilapia mossambica* (Peter). *Comp. Physiol. Ecol.*, **17**(2): 48-53.

Radhakrishnan MV, and S Hemalatha, 2010. Sublethal Toxic Effects of Cadmium Chloride to Liver of Freshwater Fish *Channa striatus* (Bloch). *Am-Euras. J. Toxicol. Sci.*, 2(1): 54-56.

**Ramlingam K, 1988.** Effect of DDT, malathion and mercury on the liver histomorphology of the fish, *Sarotherodon mossambicus. Environ. Ecol.*, **6**(3): 761-762.

**Robert T and Summerfelt RC, 1975.** Cadmium induced histopathological changes in gold fish, pathology of fishes, *W. E. Ribelin and George Migaki (Eds)*. 613-641.

**Rodrigues EL, Fanta E, 1998.** Liver histopathology of the fish *Brachydanio rerio* after acute exposure to sublethal levels of organophosphate dimethoate 500. *Rev. Bras. Zool.*, **15**:441-450.

Sakr SA and SM, Jamal al Lail 2005. Fenvalerate Induced Histopathological Changes in the Liver of the Catfish *Clarias gariepinus*. J. App. Sci. Res., 1(3): 263-267.

Sakr SA, SM, Hanafy NE El-Desouky, 2001. Histopathological, histochemical and physiological studies on the effect of the insecticide, hostathion on the liver of the cat fish *Clarias gariepinus*. Egypt. J. Aqua. Biol. Fish, **6**(2):103-124.**Sastry KV and Sharma SK**, **1979.** The effect of endrin on histopathological changes in the liver of *Channa punctatus* (Bloch). Bull. Environ. Contam. Toxicol., **20**: 674-677.

Segnar H, 1998. Isolation and primary culture of teleost hepatocytes. *Comp. Biochem. Physiol. A Mol. Integrative Physiol.*, 120:71-80.

Srivastava AK and Srivastava AK, 1994. Effect of chlordecone on the gonads of freshwater catfish, *Heteropneustes fossilis. Bull. Environ. Contam. Toxicol.*, 53:186-191.

Tilak KS, Veerajah K., Thathaji, PB and Butchiram MS, 2007. Toxicity studies of butachlor to the freshwater fish, Channa punctatus (Bloch). *J. Environ. Biol.*, 28: 485-487.

**Tripathi M, Mishra RP, Girdoniya V, 2011.** Histopathological changes in liver of a Teleost fish *Catla catla* treated with 1.2% Lindane. *J Fish. Aqua.*, **2**(1):17-19.

Van Dyk JC and GM Pieterse, 2008. A histomorphological study of the testis of the sharp tooth catfish (Clarias gariepinus) as reference for future toxicological assessments. J. Appl. Ichthyol., 24: 415– 422.

Velmurugan B, M Selvanayagam, EI Cengiz and E Unlu, 2009. Histopathological Changes in the Gill and Liver Tissues of Freshwater fish, *Cirrhinus mrigala* Exposed to Dichlorvos. *Braz. Arch. Biol. Technol.*, **52** (5):1291-1296.

#### How to cite this article

Ganeshwade RM and VD Jadahav, 2021. Histopathological changes induced by dimethoate in the liver of freshwater fish *Puntius ticto* (Ham). *Bioscience Discovery*, **12**(1):05-11. Google Scholar citation: https://scholar.google.co.in/citations?user=vPzEyC8AAAAJ&hl=en